

THE SINUSES

The sinuses are normally lined by a thin layer of tissue called mucosa. Glands within the mucosa produce a secretion called mucous. Mucous helps to moisten and clean the nose, and also helps in the sense of smell. The mucosa cells lining the sinuses have tiny hair-like structures called cilia that sweep the mucous to small openings in the sinus wall. Mucous lubricates our nose, upper and lower throat to help us swallow, speak and breathe.

The sinuses are air filled spaces within the skull. There are four groups of sinuses:

1. **Maxillary Sinuses** (Cheek Sinuses): A paired group located below the eyes and lateral to the nasal cavity.
2. **Ethmoid Sinuses** (In between the eyes, honeycomb sinuses): Numbering about **10-15** and arranged in a honeycomb pattern between the eyes.
3. **Frontal Sinus** (Forehead sinus): A large single or divided cavity above the eyebrows.
4. **Sphenoid Sinus** (Middle of Head Sinus): A single or divided space located behind the nose, nearly in the center of the skull.

Post - Nasal Drip is normal when the consistency is naturally lubricating which causes it to be unnoticeable. When it changes concentration and consistency, then we feel it. Many disease processes or medications can cause this change.

Under normal circumstances the mucous produced in the sinuses is cleared in a self-cleaning process performed by small hair cells called **Cilia**. However, if the natural openings between the sinuses and the nasal cavity are blocked, the mucous can accumulate in the sinuses. Anything that blocks the outflow of this mucous can lead to sinus pressure, pain, and infections. The illustration above shows a schematic of this cleaning process. The sinus shown here is the maxillary sinus, and its opening is antigravitational high along the medial wall. The large arrow represents the path the mucous from the sinus takes as it passes into the nasal cavity. Once the mucous reaches the nasal cavity it is then swept back towards the back of the throat and swallowed. The average person actually produces two to four cups of mucous per day which naturally lubricated the airway facilitating breathing, speaking and swallowing.

DIAGNOSIS OF SINUS INFECTIONS

Diagnosis of **sinus infections** (called sinusitis) is made based on symptoms and physical examination. Symptoms of a sinus infection include pain and pressure in the facial region or behind the eyes, fever, purulent nasal discharge with increased post-nasal drainage, and nasal congestion. If the infection is quite severe it can lead to redness and swelling of the skin near the eyes. Headaches can of course be caused by many conditions other than sinusitis, so the challenge is to determine if the sinus condition is the cause of the symptoms. Unfortunately, sinus symptoms are non-specific in presentation with many different inflammatory conditions causing the same symptoms. Viral infections, allergic disease, and environmental reactions can cause similar symptoms as a bacterial sinus infection.

Physical examination is useful, but it is impossible to see into the sinuses in someone who has not had previous sinus surgery. In some cases one can actually see pus coming out of the sinuses, which confirms the diagnosis. Since the sinuses are difficult to see, the physician may rely on x-rays to help make the diagnosis. The simplest x-ray is called a plain film and it shows some of the basic structures in the skull but the Standard of Care is a CAT scan image of the Sinuses. Iluma Cone Beam CT Scan is available in the office. It offers high resolution images at **1/6** the radiation exposure compared to a traditional scanner.

Pacific Neuroscience Institute | 310-829-8701

Playa Vista | 424-443-5530

Saint John's Medical Plaza | 310-829-7792

Torrance | 310-829-7792

Brentwood | 310-477-5558

11645 Wilshire Blvd. Suite 600

Los Angeles, CA 90025

THE SINUSES



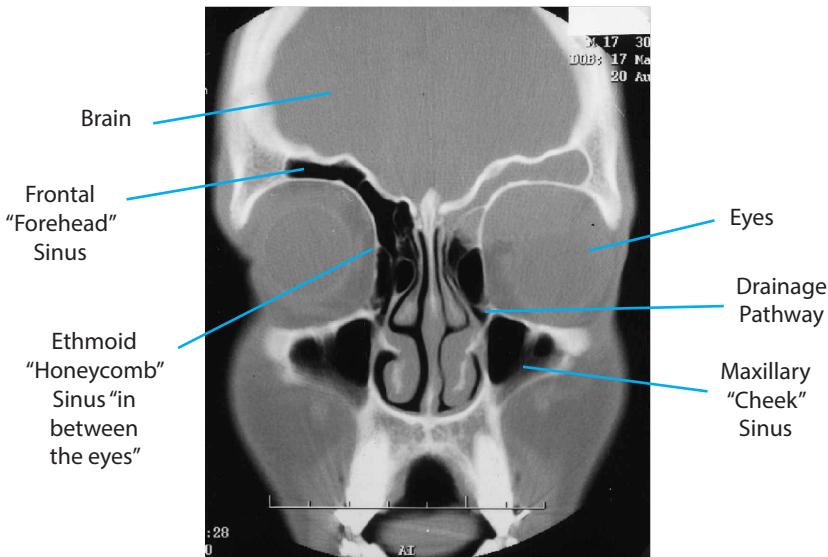

Coronal CT Scan of Sinuses



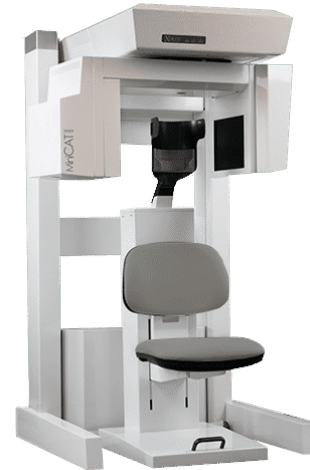

Low Dose CT Scan Machine

This picture shows a coronal CT scan of normal sinuses and the Mini-CAT ultra low radiation dose, rapid 10 second CAT scan machine. On this scan, the bone is white, and air shows up as black. In the healthy state the sinuses are filled with air, and therefore will be totally black. The sinuses are normally lined by a thin layer of tissue called mucosa. This mucosa should not be seen on the CT scan. With chronic sinusitis, there will be thickening on the mucosa and it will show up as an abnormal gray area on the walls of the sinuses. Cysts, Polyps, and Pus/Fluid Levels can be diagnosed.

TREATMENT OF SINUS INFECTIONS

The first line of treatment for sinus infections is a combination of antibiotics and other medical measures. There are many antibiotics available which are active against different types of bacteria. In addition to antibiotics, oral decongestants (Advil Cold Sinus) are useful. Nasal decongestants like oxymetazoline (Afrin) may be effective for a short time, but should not be used for more than five days. Long term use of oxymetazoline can produce what is called a "rebound" effect; after stopping the medication the nasal mucosa becomes even more swollen.) If there is a history of allergies, anti histamines may be useful. Nasal Steroid Sprays are very helpful to decrease the inflammation.

In addition to these medicines, it is often helpful to irrigate the nasal cavity with a salt water wash solution (Neil Med Sinus Rinse). This helps to keep the nasal mucosa moist and cleans the nasal cavity. If sinus infections persist despite maximum medical treatment, surgery may be necessary.

